SKIN PATHOLOGY



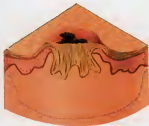

Keratoacanthoma



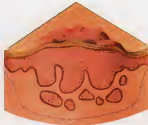

Nodular basal cell
(cancerous)



Morpheic basal cell
(cancerous)



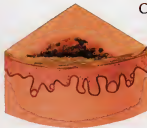

Dysplastic nevi



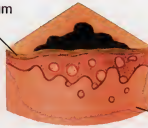

Malignant melanoma
(cancerous)



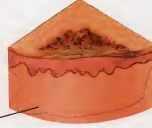

Actinic keratosis

Corneum

Epidermis

Dermis

SKIN PATHOLOGY

